

CLINICAL PHOTOGRAPHS

Maxillary sinus iatrogenic foreign bodies

Raluca Enache

ENT Sarafoleanu Medical Clinic, Bucharest, Romania



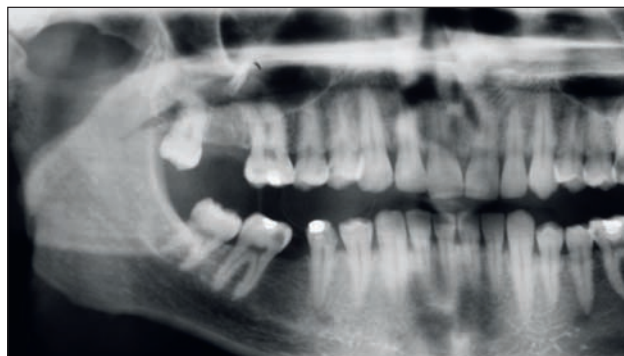

Figure 1 Dental panoramic radiography – foreign body of the right maxillary sinus



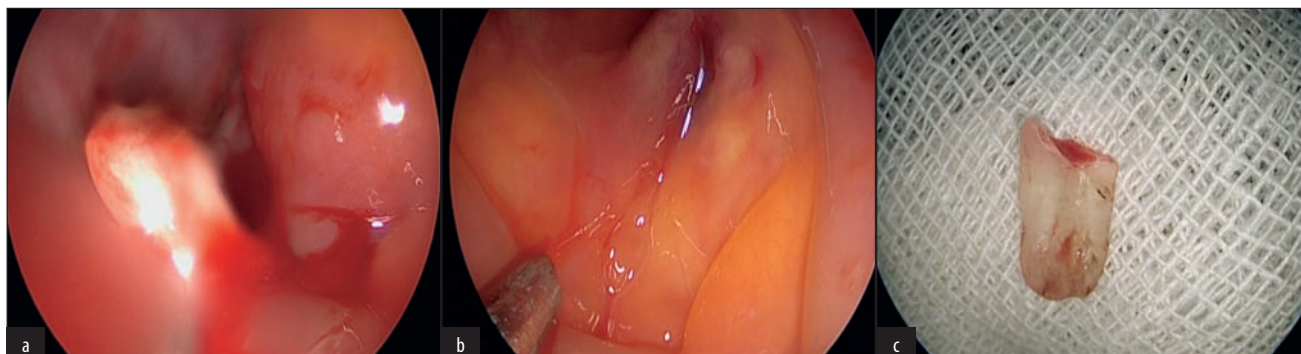

Figure 2 Endoscopic sinus surgery: (a),(b) right maxillary sinus foreign body, congestion and inflammation of sinus mucosa and serous secretions; (c) intrasinusal foreign body - tooth fragment.